Tongue

⇒ Highly muscular structure present on bottom of buccal cavity

Mandible / Hyoid.



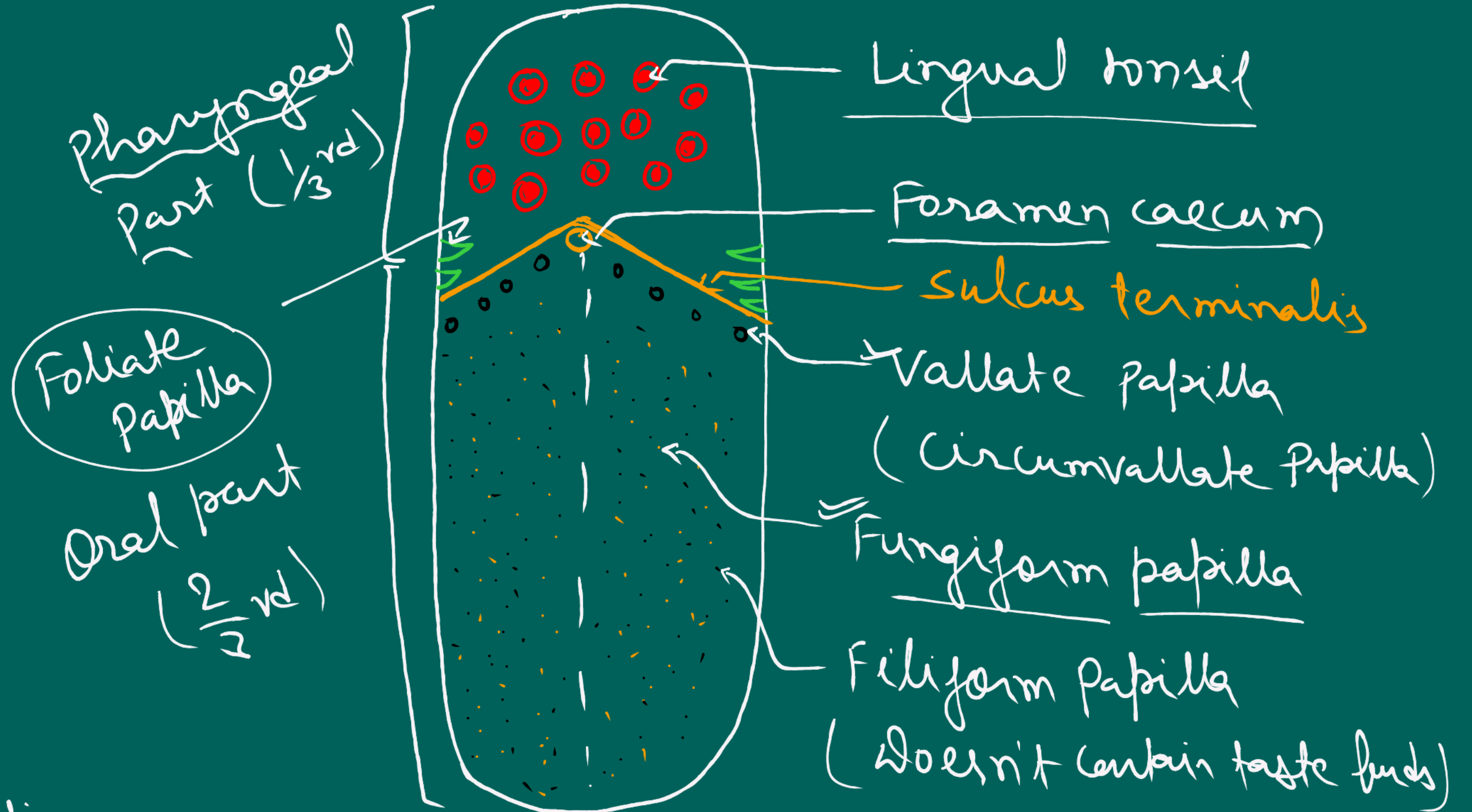

Tonsillitis - Painful inflammation of tonsil.

Pharynx:



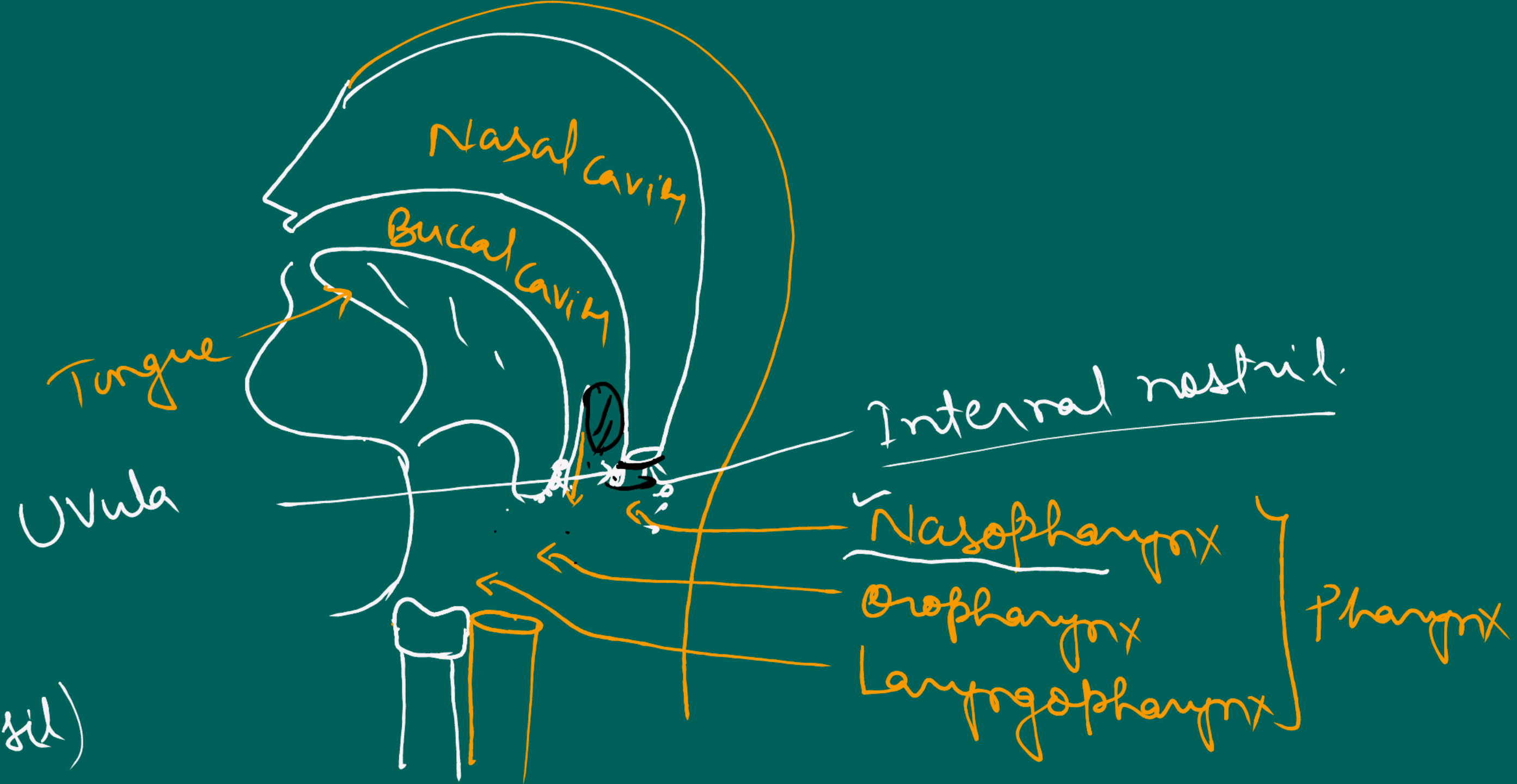

Adenoid (Tonsil)

Palatine tonsil - oropharynx

✓
Walden's ring

↓
Tubal tonsil

Buccal cavity / pharynx - lined by
non-keratinized stratified
squamous epithelial tissue.

Esophagus

Muscles

↳ Skeletal muscle

↳ Striated muscle

↳ Smooth muscles /

Striated muscle

↳ Smooth muscle

