

Large intestine

⇒ Posterior most part of alimentary canal.

⇒ Diameter = 7 cm

⇒ 1.5 m

2.5 - 4 cm
6 m



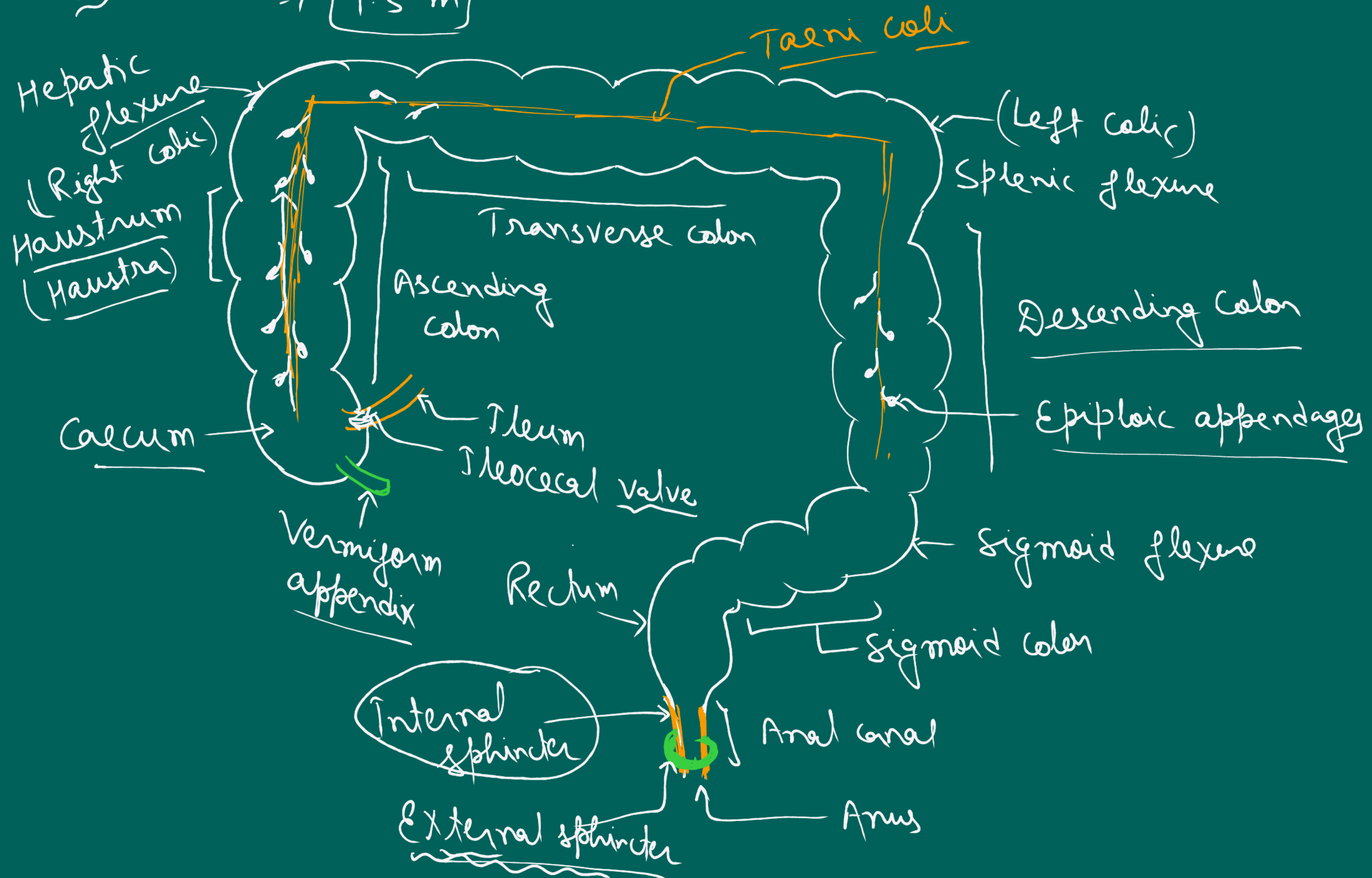

Anatomy of human alimentary canal :-



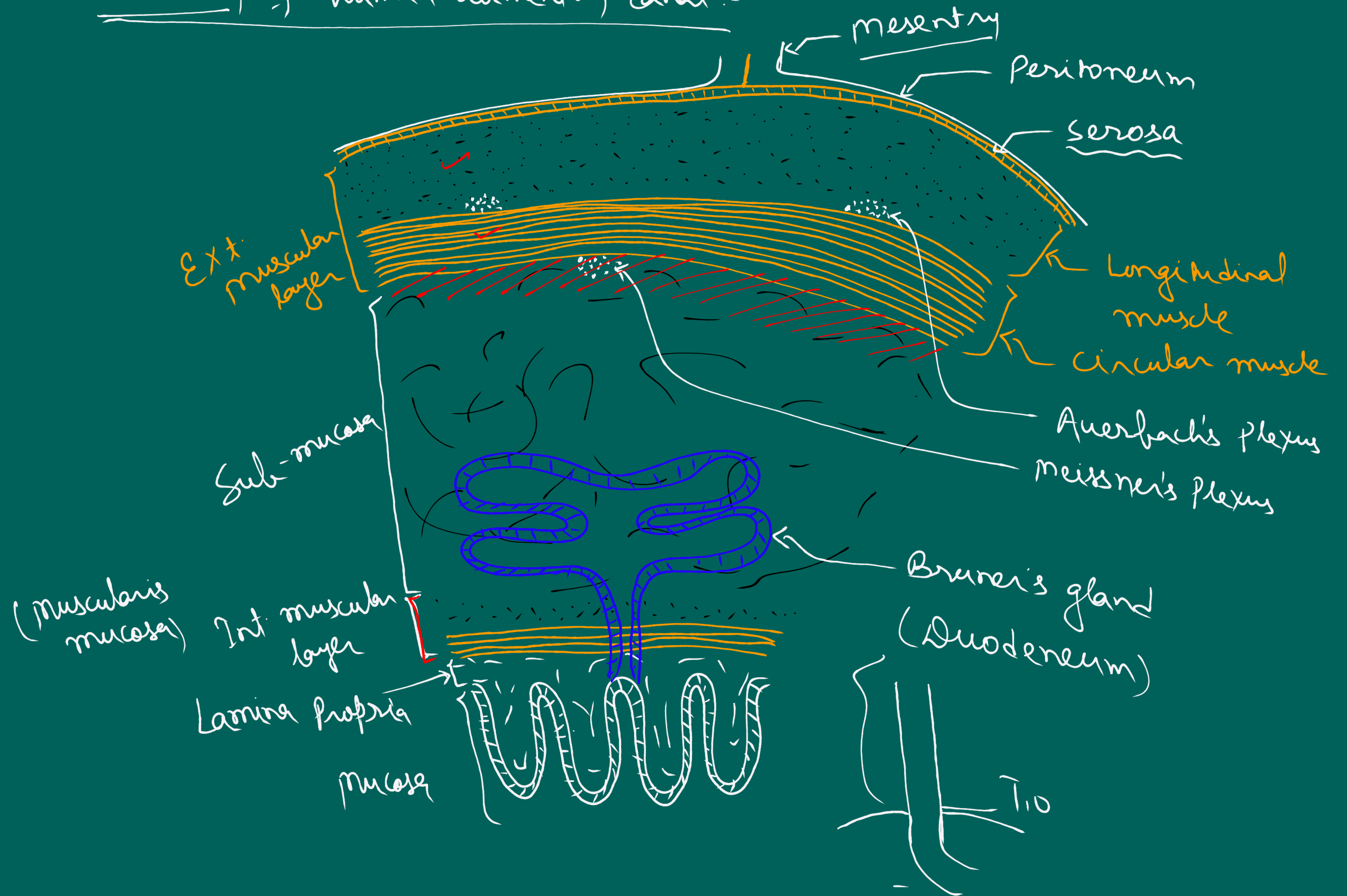

Oesophagus

↳ White fibrous connective tissue

↳ Tunica adventitia

⇒ Sub-mucosa :-

Thickest
✓✓



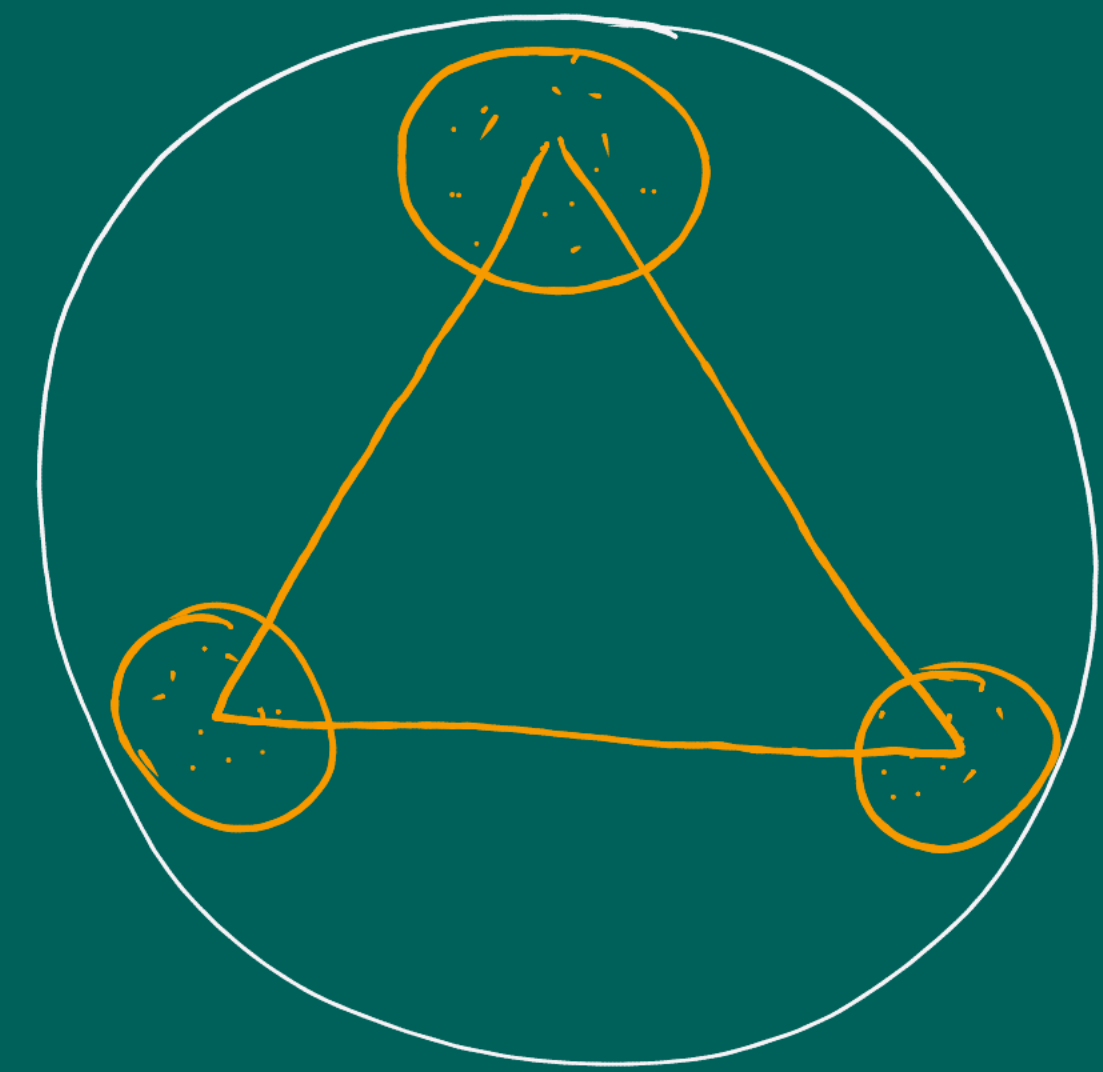

Appendicitis - painful inflammation of appendix.

Appendectomy surgically