

Digestive glands

Salivary gland :-

Exocrine gland

Parotid gland - 2

↳ Largest salivary gland.

Duct of Stenson

Sub-lingual gland - Smallest

↳ 2

Duct of Rivinus

Sub-maxillary or Sub-mandibular

Duct of Wharton



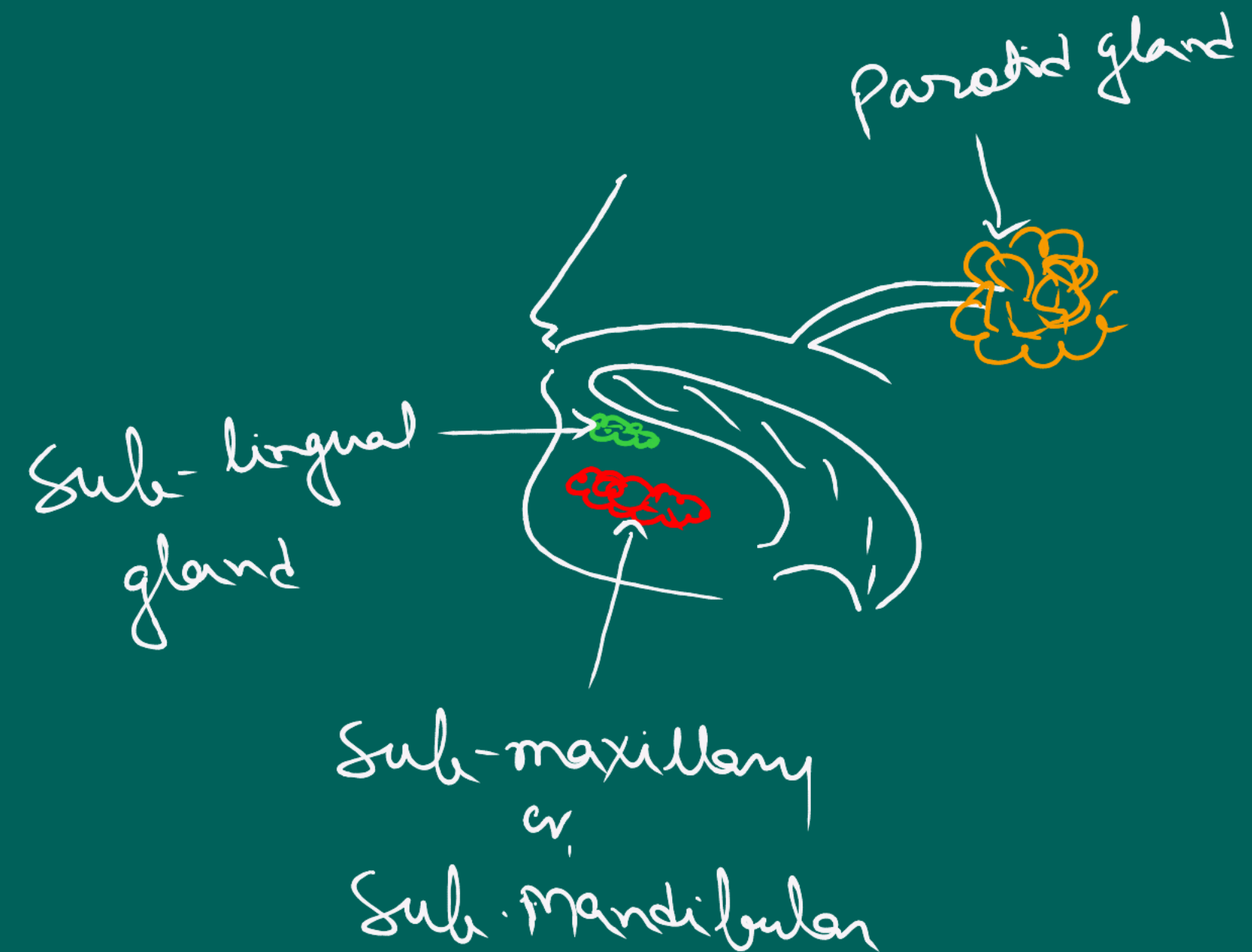

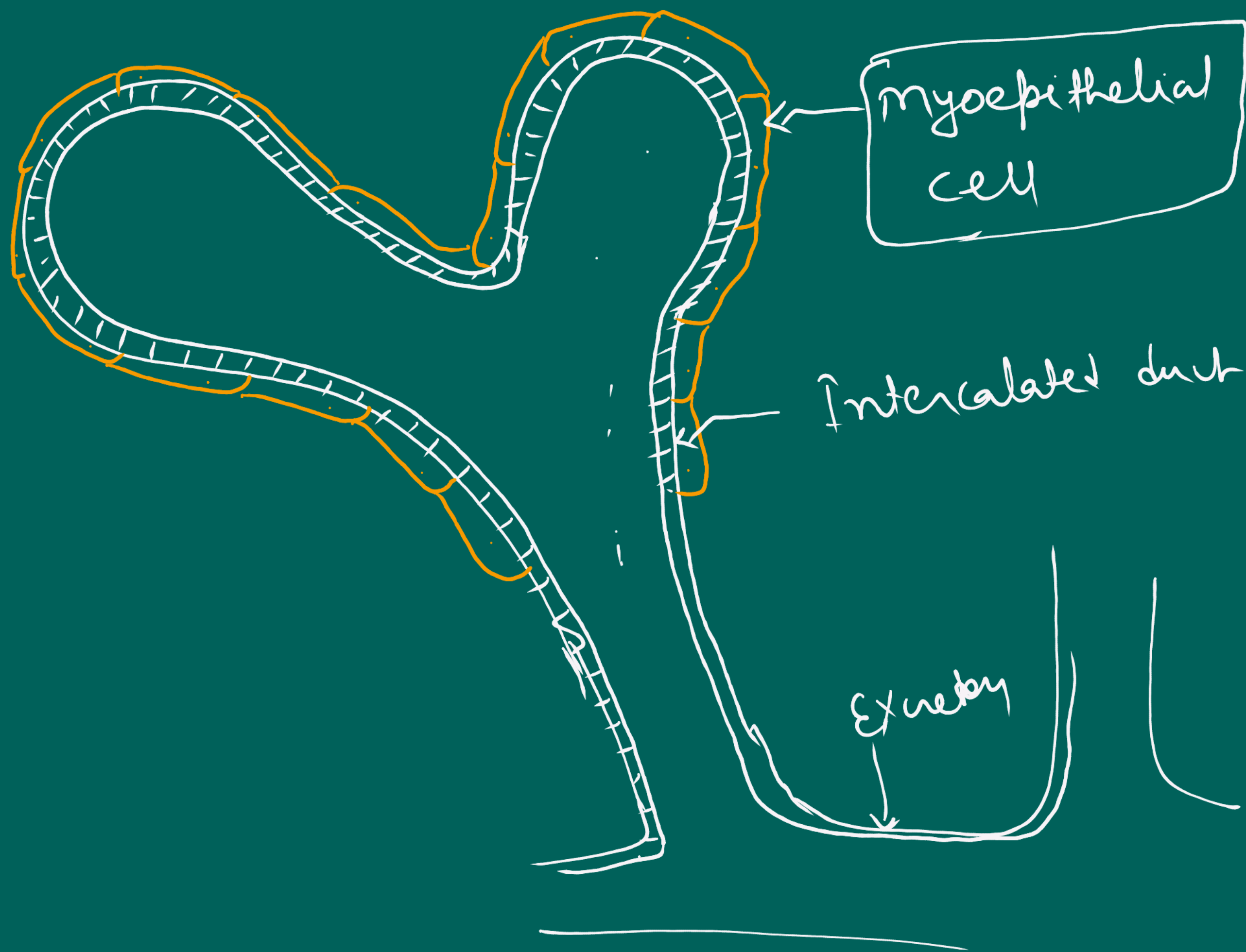

Pancreas :-

Heterocrine gland

↳ Exocrine tissue + Endocrine tissue

Location



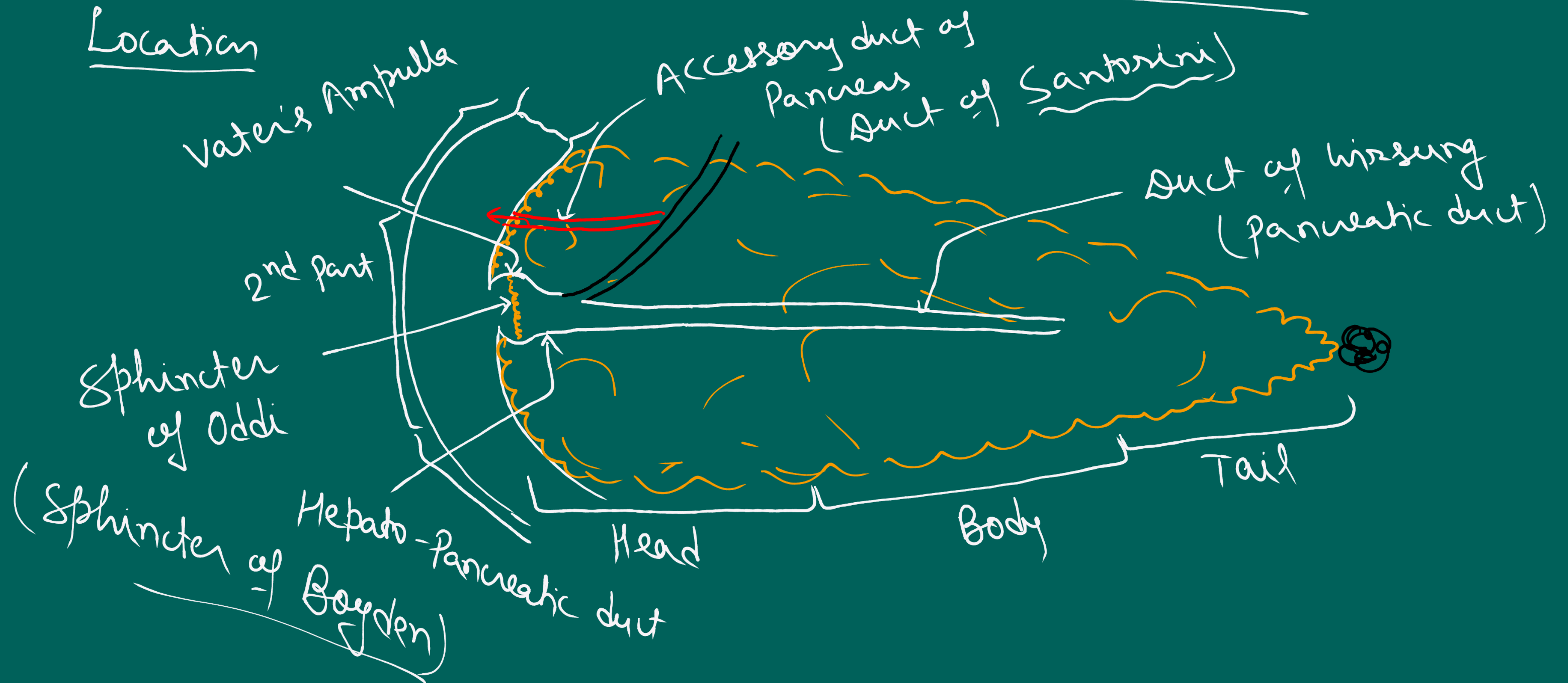

Anatomy (Exocrine Part)



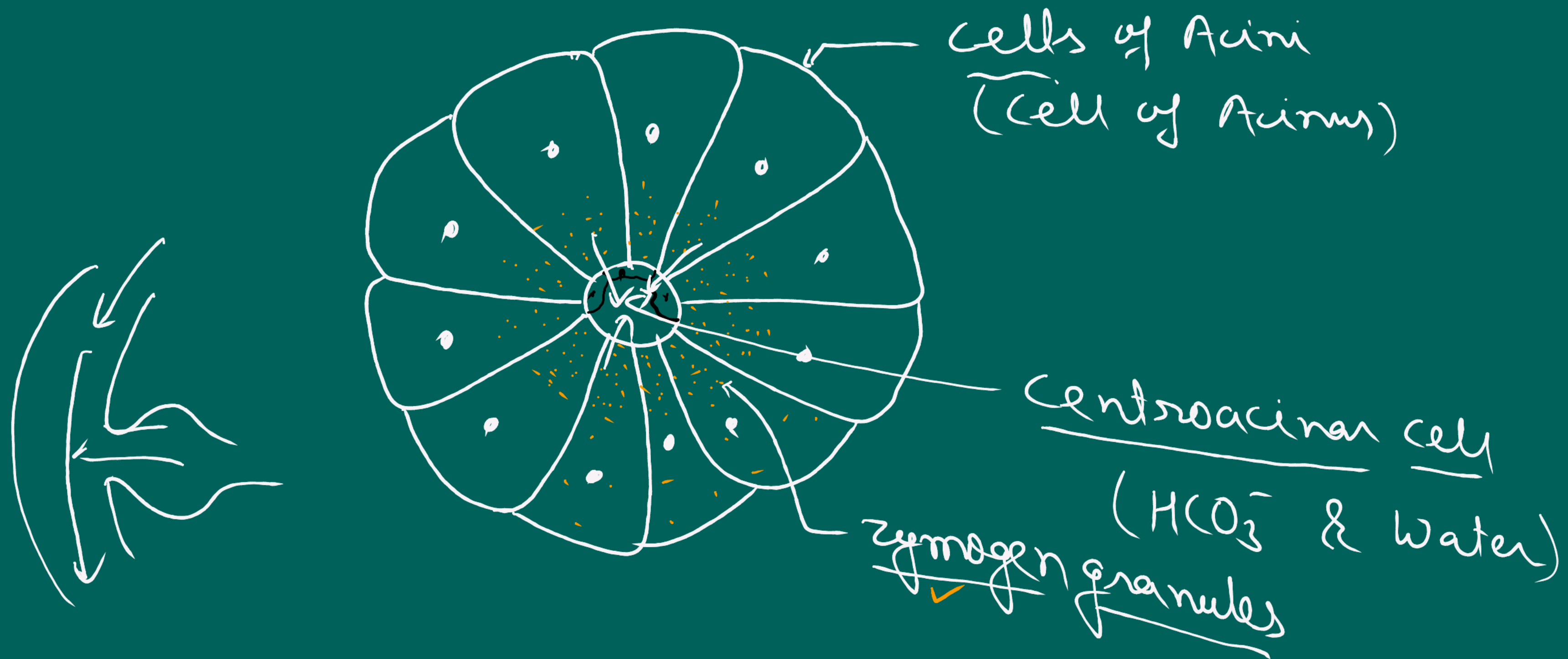

Liver

⇒ Largest gland of vertebrate.

Location:- Upper region of abdominal cavity on right side.

Morphology - 4 lobes.

Right lobe, Left lobe, caudate & Quadrate



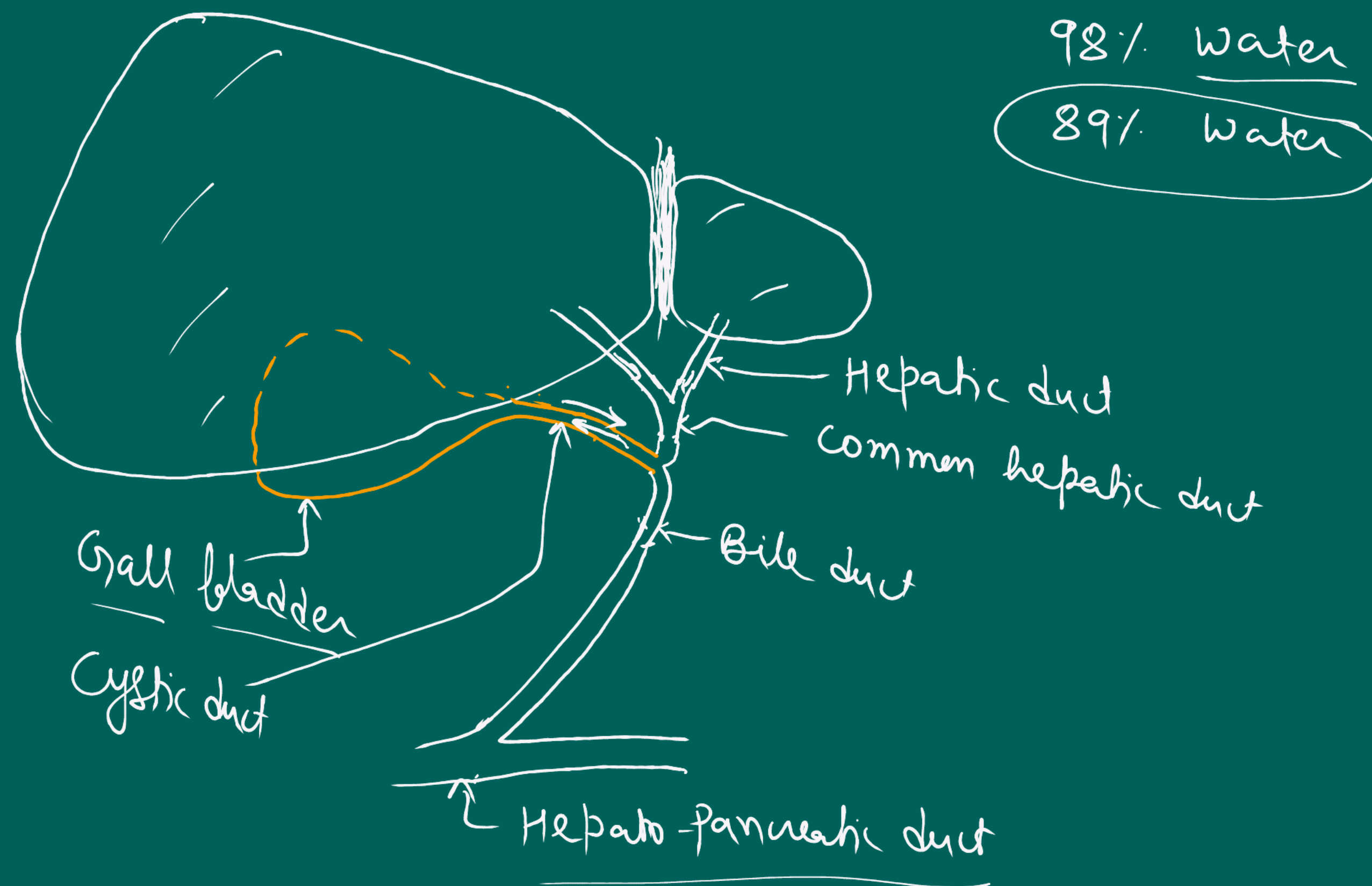

Anatomy :

